

Case: Mysterious Bruises

- Frisco, M/N, white poodle, 7yrs old, deaf, cataracts
- Adopted from shelter 10/2017
- Owners: David Salinas and wife, Casey
- They lived in first floor apartment with outside balcony/courtyard with vertical railings
- David was just finishing Austin PD Academy, had been hired by Kyle PD

2

The Beginning

- On 4/22/17 Frisco presented at the ER laterally recumbent, low body temp, depressed mentation, painful, suspicious bruises all over body, tongue laceration, multiple rib fractures on both sides of the chest, elevated liver enzymes, bilateral lung contusions and breathing difficulty
- Clotting time normal
- Bruises were spreading, so outlined areas with black marker

Client History Provided

- Initially told vet that when David got home, he let Frisco out of kennel. Took for a walk later and dog gave up half way. When picked up he yelped and bit him. When Casey came home, would not get up and tried to bite her when moved
- No history of trauma per owners
- 2-4 wks ago similar episode of pain, not as bad, taken to vet

ER Vet

- Explained significance of injuries, due to severe blunt force trauma; the treatment and diagnostics needed
- Initially declined, wanted to take home and pain meds; then authorized lab work; also took rads
- Asked 2 more times about trauma and owners unaware what caused injuries
- Notified Austin PD, informed owners; then authorized treatment and care
- APD officer took photos of injuries
- Dog seized; APD Animal Cruelty Detective to respond 4/24/17

APD Photos 4/22/17: total of 7 photos





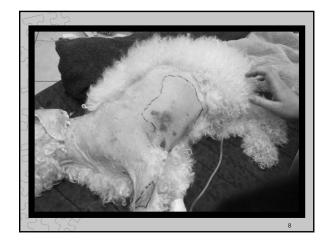



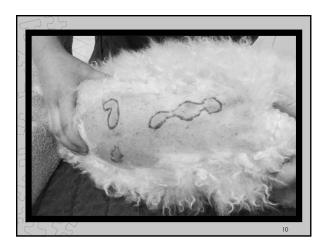



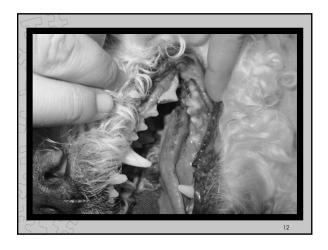

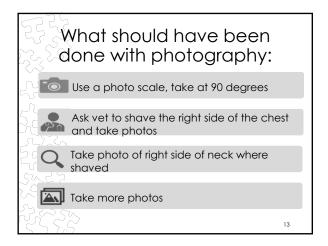



- Multifocal bruising along dorsal neck and dorsal body
- Bruising from left axilla to ventral/lateral thorax/abdomen over 10x7cm area. With associated subcutaneous emphysema along left lateral thorax
- Bruising along left ear Bruising along both forelimbs with pain and swelling
- Pain and swelling on spinal area
- Bruising dorsal neck



















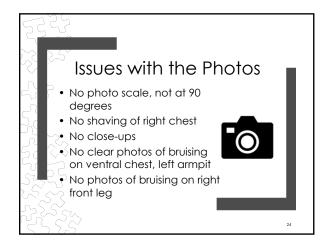

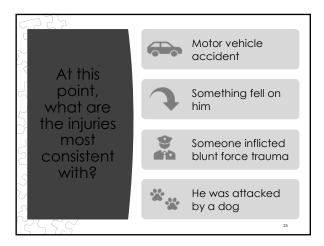



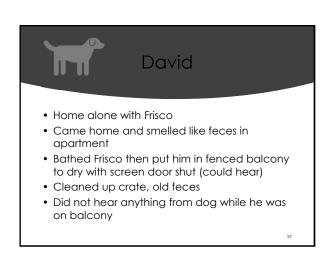

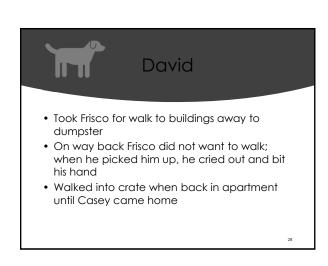

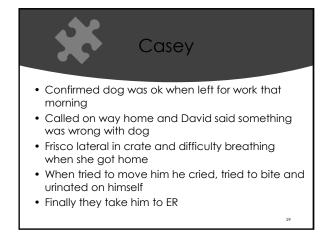

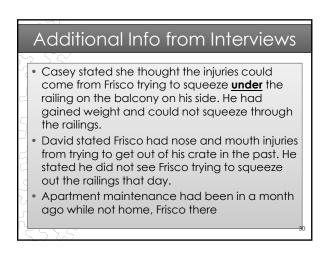

Seizure Hearing set for May 2, 2017: Need more info

- · Review regular vet medical records
- Review grooming records, interview groomer
- Need to get scene photos and analysis: measure openings on balcony, under railings, height
- Interview apartment maintenance man

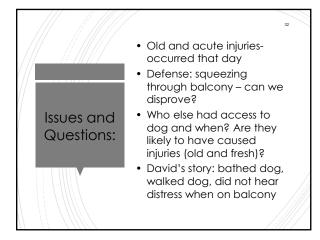

Zippy Vet Records: Background from Interviews

- Casey and David stated that Frisco sometimes does not want to walk much on leash walks.
 According to Casey, this started about a month ago. When she picked him up, he cried out.
- Casey also stated Frisco has an intermittent history of not wanting to eat and lethargy that lasts for about a day or so. Casey stated took to vet 1 month ago for Frisco being sluggish and unresponsive

Zippy Vet Records

- Casey took Frisco to Zippivet on 3/20/17 for vomiting for 3 days, not eating or drinking and lethargy; some soft stool 3/19/17
- Exam findings included bilateral cataracts, dehydrated, painful abdomen, harsh lung sounds, neurologic deficits in his hind legs.
- Casey declined diagnostic testing including lab work and x-rays. He was treated with fluids, anti-nausea injection and antibiotics.
- Note: 10/16 weight 16#, 3/17 19# (17% gain)

34

Grooming History

- Frisco has been to Petco for grooming by 3 different groomers on 4/3/17, 1/28/17 and 11/9/16.
- Records state Frisco is a very good boy for the grooming. Groomers stated had never had a problem

Balcony-Residence Area: Photos taken May 1, 2017

Copyright Melinda D. Merck









Apartment Maintenance

- According to the Apartment
 Maintenance Records, on 4/13/17 Jose
 Aguerta entered the apartment to fix a door and the stove.
- According to his signed statement the dog was in the kennel, came out and saw him then went back inside the kennel. The dog did not bark and he did not have contact with Frisco.

Seizure Hearing May 2, 2017

- Shelter vet testified
- When asked if it was <u>possible</u> Frisco could have squeezed through the railings and caused his injuries, she said yes
- Judge, first day on the bench and former defense attorney: found no cruelty and ordered dog returned

42

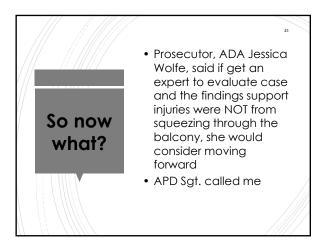

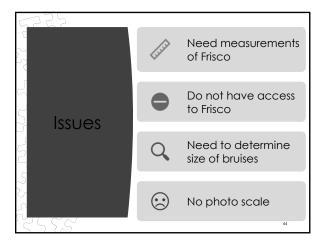

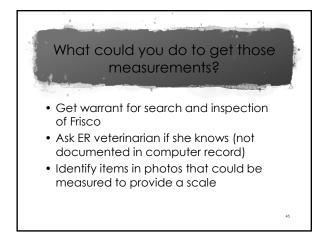

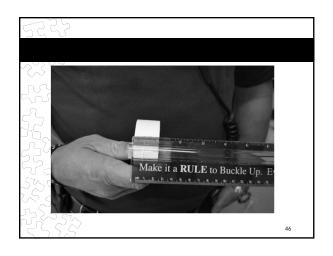



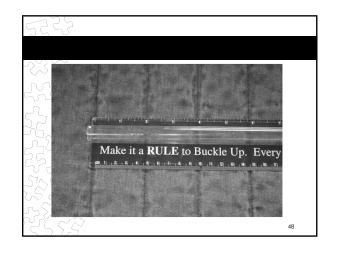



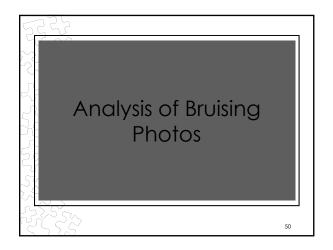

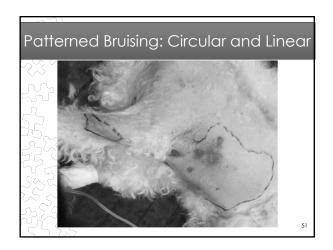



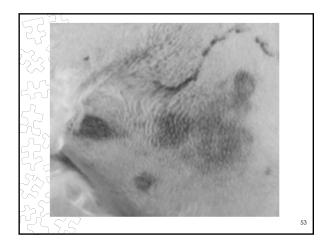

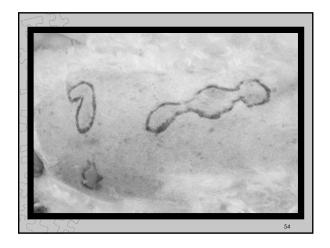

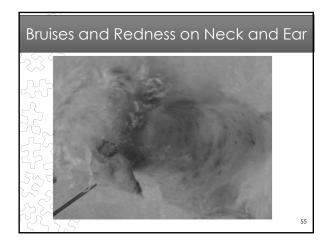



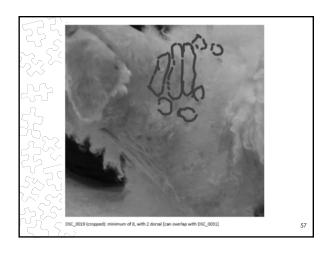

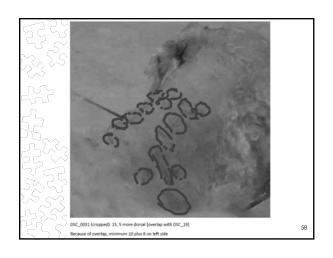

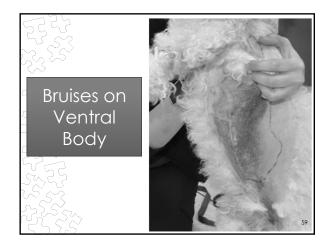

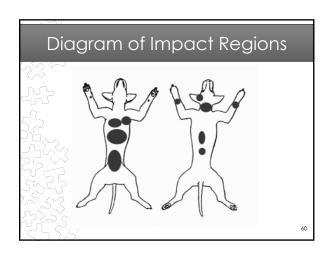

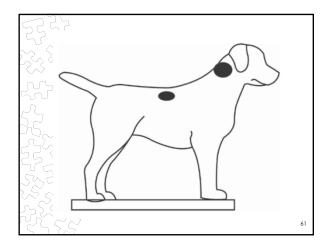

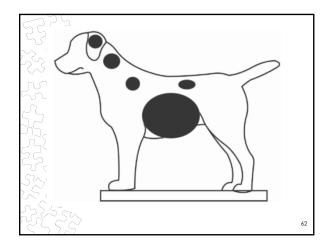

Summary of Bruising

- 14 séparate blunt force impacts to ventral chest, armpit, abdomen, groin/penis, left front shoulder, left and right front legs
- 6 separate impacts to top of chest/abdomen region
- 18 impacts to neck (possible crushing by a hand)
- 1-2 impacts to left ear/head
- None associated with the rib fractures

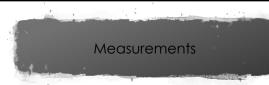

- Circular and linear bruises all appx 1/4 -3/8" diameter or width
- Head: appx 5 inches across dorsal cranium
- Across shoulders wider than head
- The chest is wider than the shoulders

Analysis of Rib Fractures

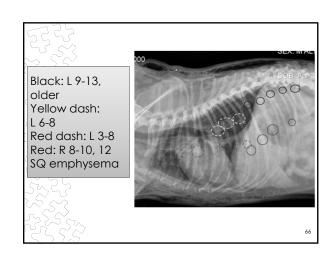

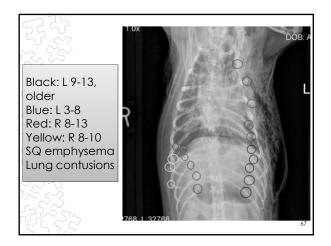

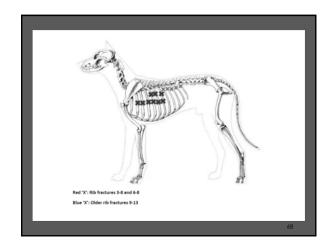

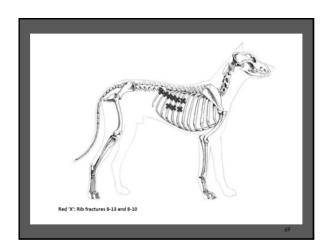

Considerations for Cause of Rib Fracture Patterns

- Frisco was thrown again the wall broad surface impact or could impact something protruding from wall or corner
- Motor Vehicle Accident
- Stomping
- Squeezed through balcony railings compression
- Struck with linear type weapon

70

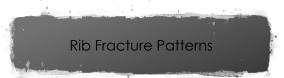

- Stomping expect depression of fractured areas
- Focal linear pattern- not typical when impact broad flat surface
- Compression fractures at top and lower portion of ribs
- No signs of MVA and pattern inconsistent
- Bilateral lung contusions: blunt force to both sides of the chest

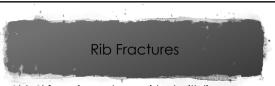

- 4 blunt force impacts, consistent with linear weapon
- Older rib fractures: min. 1-2 weeks old per radiologist, 1 blunt force impact
- Vet history: 4 wks prior presented for pain, lethargy, vomiting, harsh lung sounds, evidence of middle spinal injury (neurologic deficits hind legs)
- Cause of pneumothorax, chest SQ emphysema

Copyright Melinda D. Merck

Additional Analysis

- Acute blunt force trauma spreading of bruising
- Elevated liver enzymes: trauma to abdomen
- Low body temperature: shock, severe trauma
- SQ emphysema around neck: consistent with grabbing by hand, shaking
- Laceration to tongue: blunt force trauma to muzzle

Summary of Injuries by Region

• Head: 2 blunt force impacts (BFI)

• Neck: 18 BFI, possible hand grabs

• Shoulder and legs: 5 BFI

• Chest: 13 acute, 1 older BFI

• Abdomen: 6 BFI

• Trauma all over his body: top, both sides, underneath, head, neck, shoulder, front legs

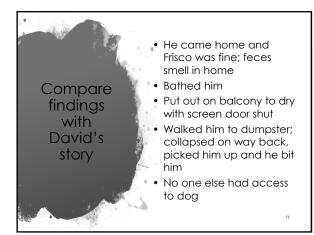

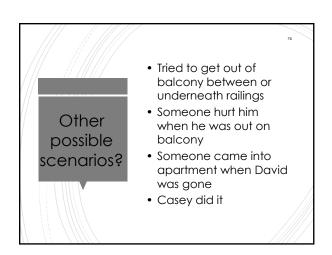

ADA Jessica Wolfe Out on maternity leave Took to Grand Jury December 2017 Detective testified, then myself Casey Salinas then David testified True Bill: Indicted for Felony animal cruelty

Trial: August 2018 Jury removed – had to discuss my testimony Judge had ordered Frisco could not be referred to as a 'victim' Was concerned that I would testify to the patterned bruising and offer expert opinion as to the type of weapon used – thought it was 'speculation' Told him I would speak to having linear type weapon and circular characteristics but could be two separate weapons





















